

EQUINE TOMOSYNTHESIS

Tarsus (L0020, 10 Sep 2019)

Jumping mare 10 years old. Lameness both front feet on hard ground on small circle. Synovitis of the right front fetlock joint, dynamic flex test positive (degree 3 from 4). Synovitis of the right tarsal joint, dynamic flex test was negative. EqueTom and DR x-ray images was make for comparative evaluation of findings.

RH Tarsus

There is osteophyte formation involving the centrodistal joint (observed clearly on EqueTom) and narrowing articular margins space the dorsal aspect of tarsometatarsal joint.

DTS



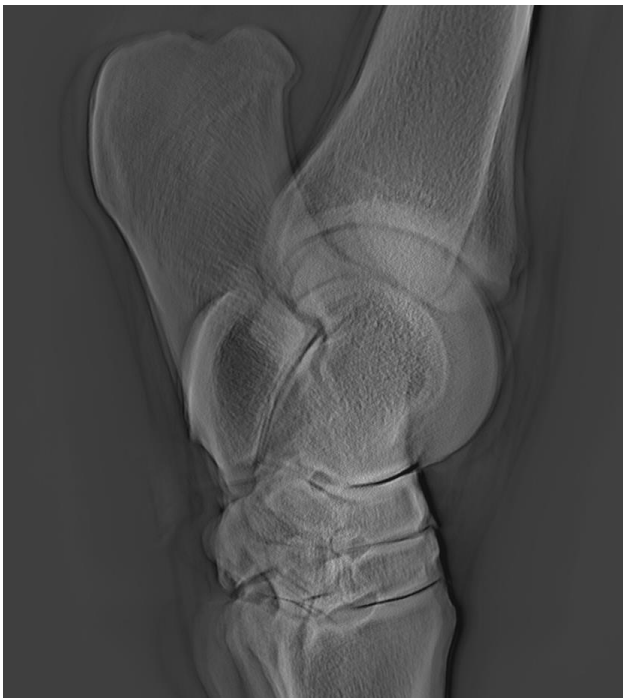

RAD



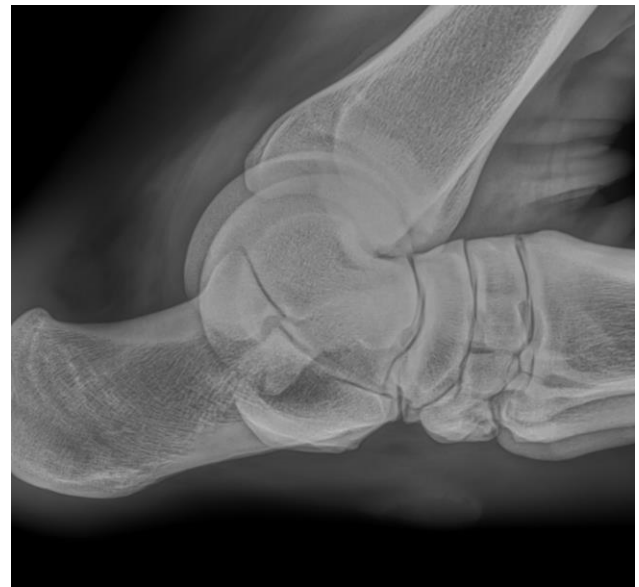

Diagnosis: degenerative joint disease.