EQUINE TOMOSYNTHESIS

Foot (B0024, 18 Dec 2019)

In the right front hoof, there is a contrast line of the front wall of the hoof capsule from the hook, in the direction to the corolla.



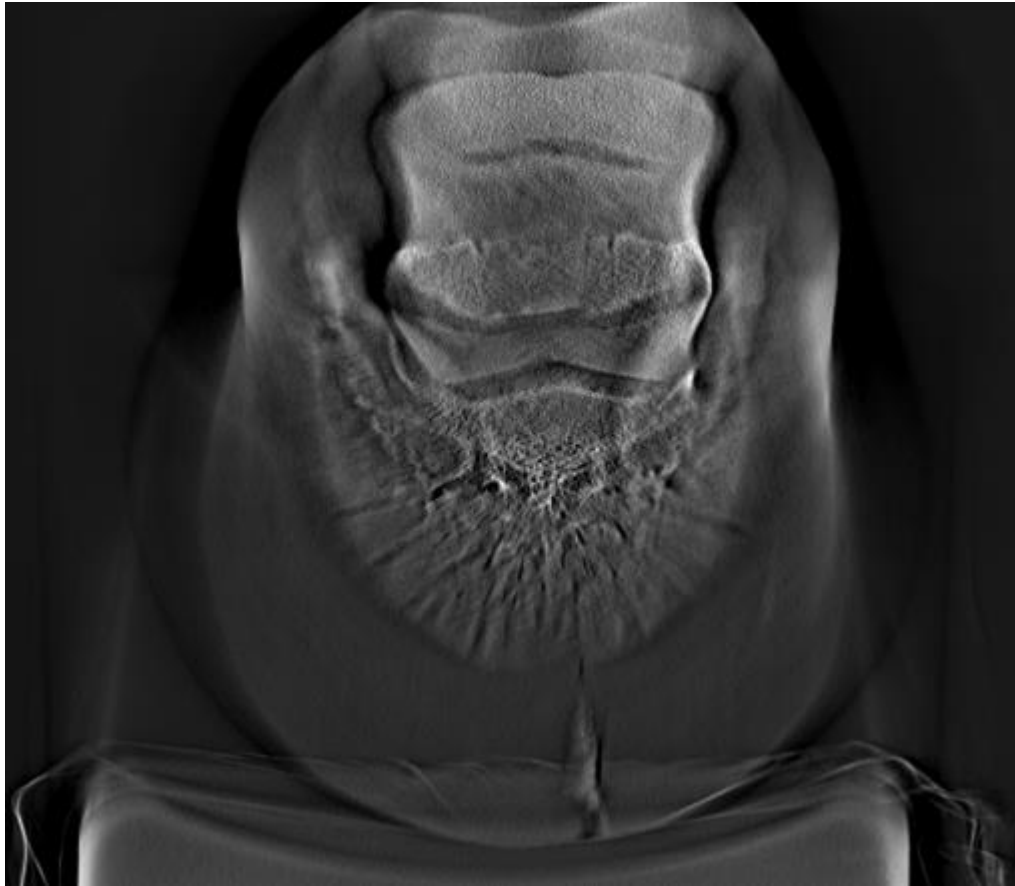

Diagnosis: Crack of the hoof wall.