

## EQUINE TOMOSYNTHESIS

Fetlock (00011, 16 Apr 2019)

On the DTS images of the fetlock joint in LM projection, an isolated bone cartilage fragment is visualized in the region between the apex of the medial proximal sesamoid bone and the medial condyle of the metacarpal bone.



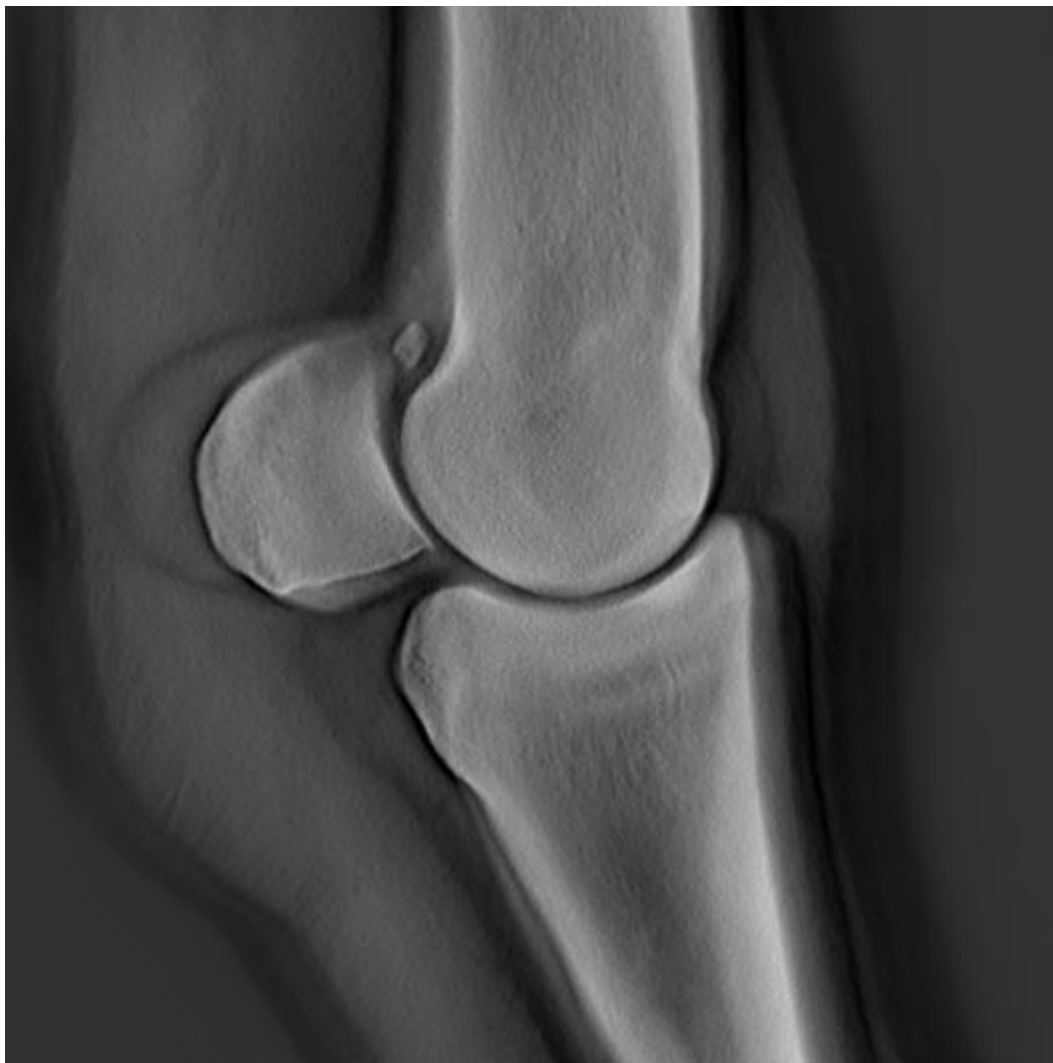

**Diagnosis:** Osteochondrosis of the fetlock joint.