

EQUINE TOMOSYNTHESIS

Fetlock (L0020, 10 Sep 2019)

Jumping mare 10 years old. Lameness both front feet on hard ground on small circle. Synovitis of the right front fetlock joint, dynamic flex test positive (degree 3 from 4). Synovitis of the right tarsal joint, dynamic flex test was negative. EqueTom and DR x-ray images was make for comparative evaluation of findings.

RF Fetlock

There is modeling of the articular margin the distal aspect of the lateral proximal sesamoid bone.

DTS

RAD



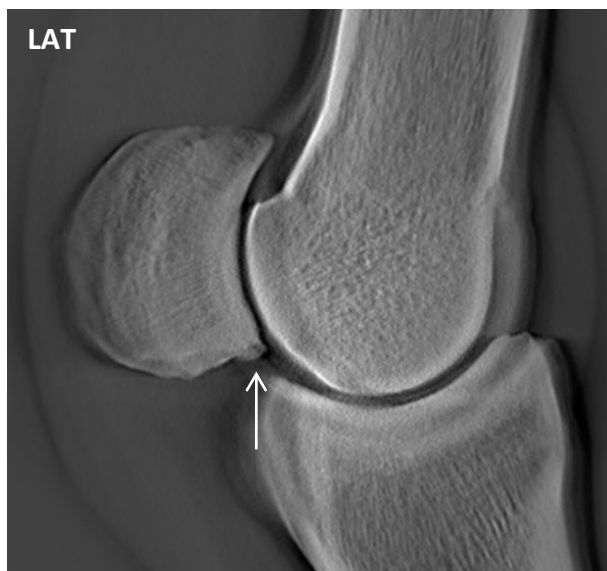

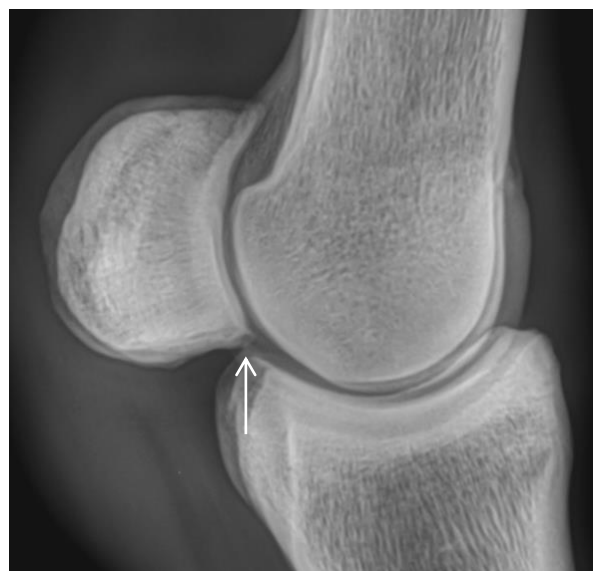

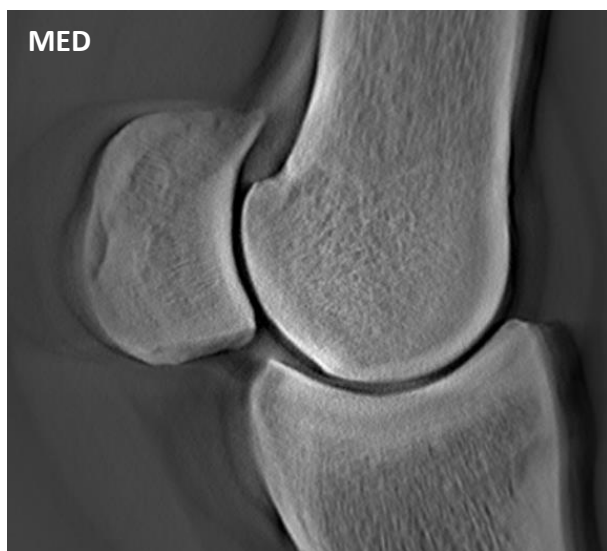

Diagnosis: degenerative joint disease.